LUMBAR SPINE | standing



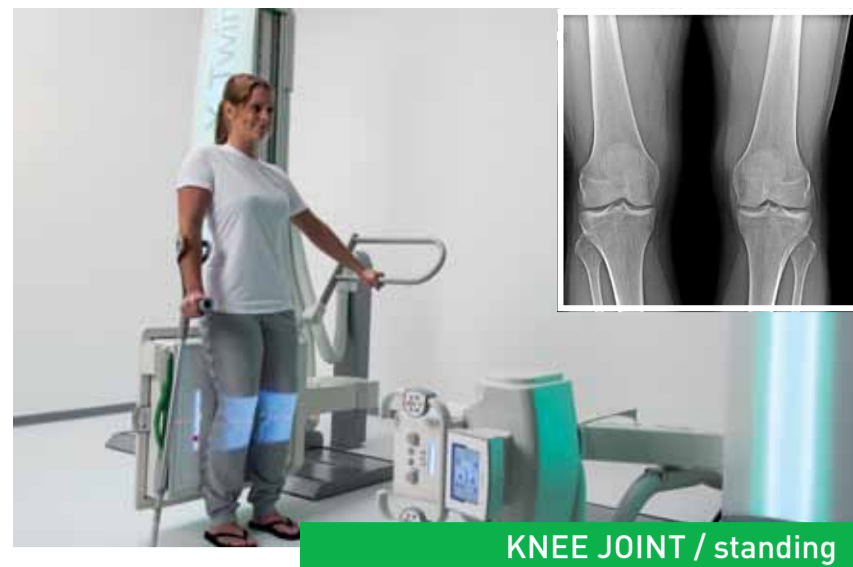

KNEE JOINT | standing



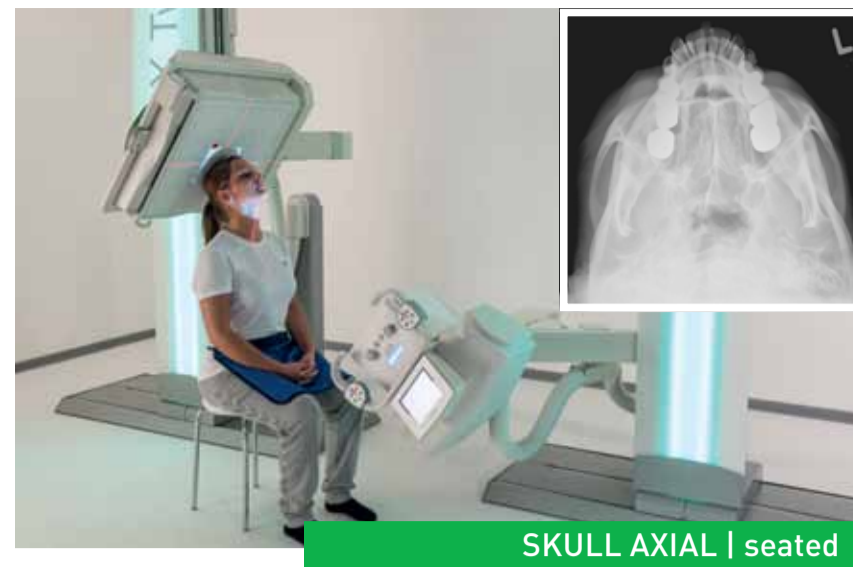

SKULL AXIAL | seated



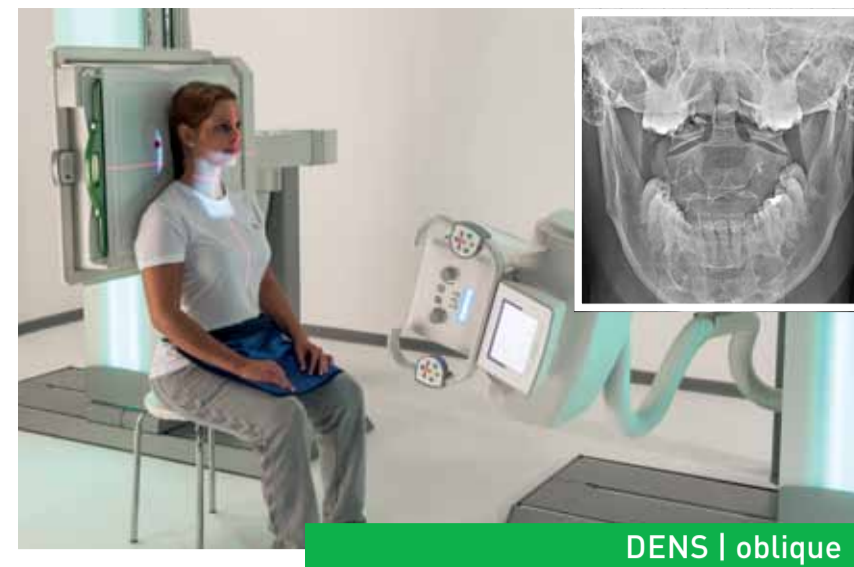

DENS | oblique



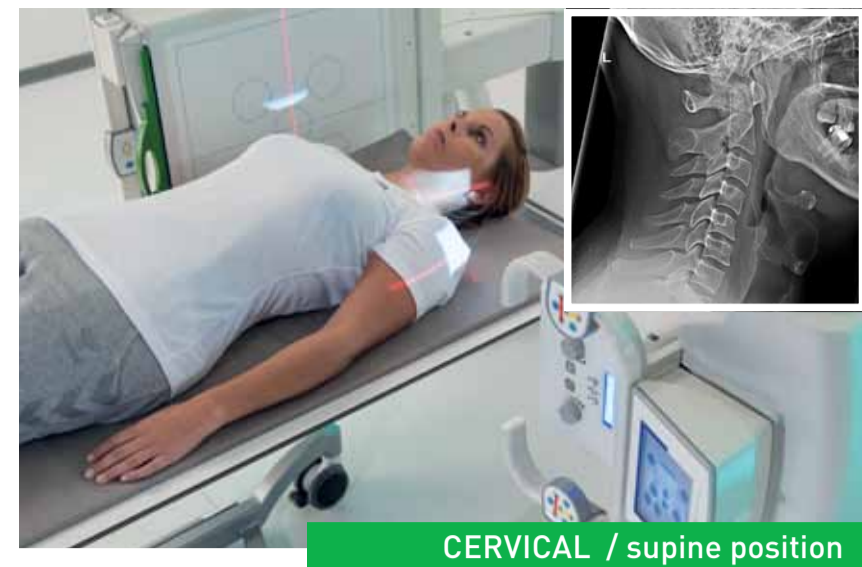

CERVICAL / supine position

X TWIN Digital X-ray

roesys
Digital X-Ray Systems



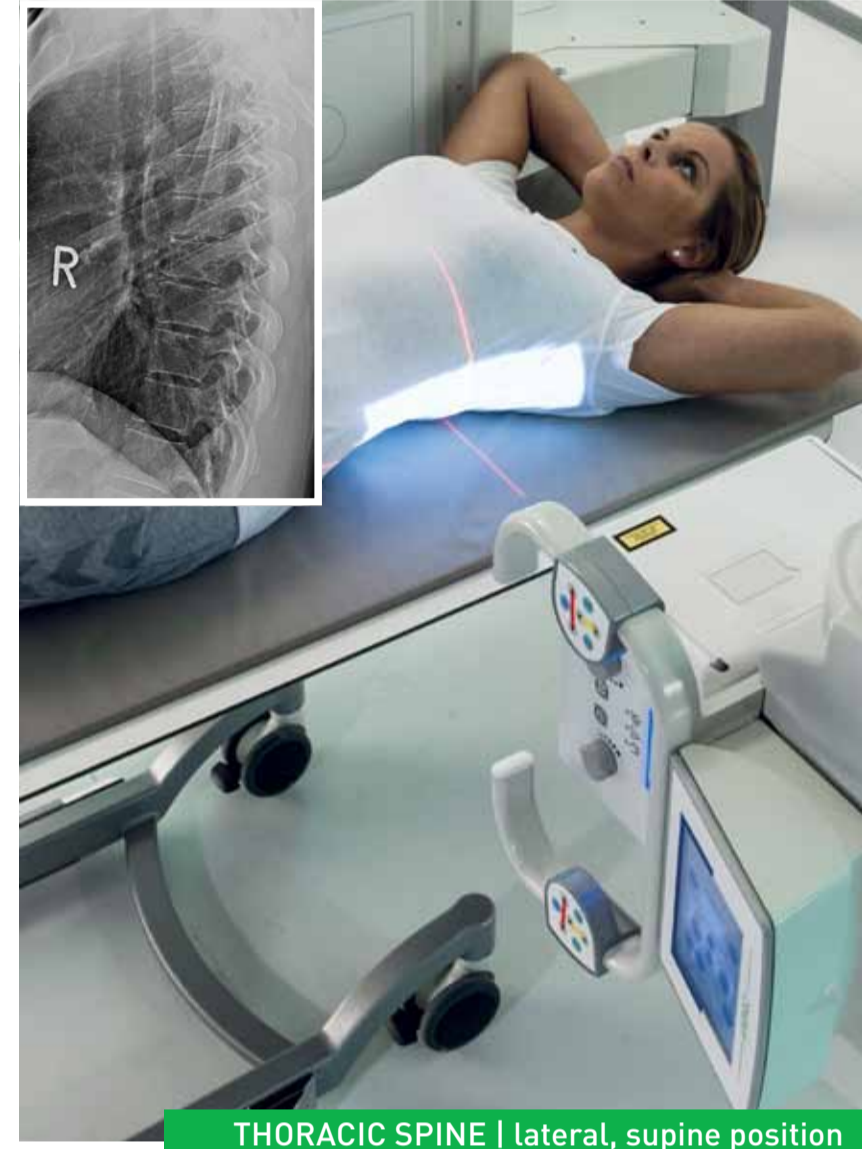

THORACIC SPINE | lateral, supine position



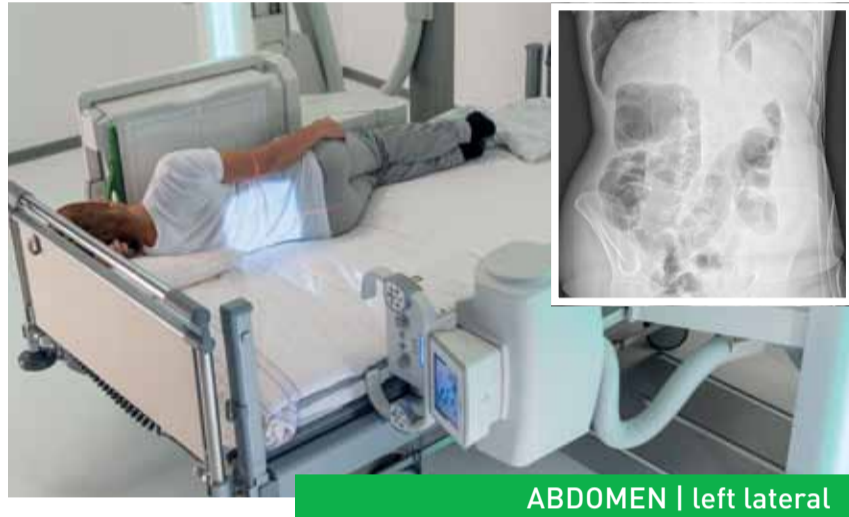

ABDOMEN | left lateral



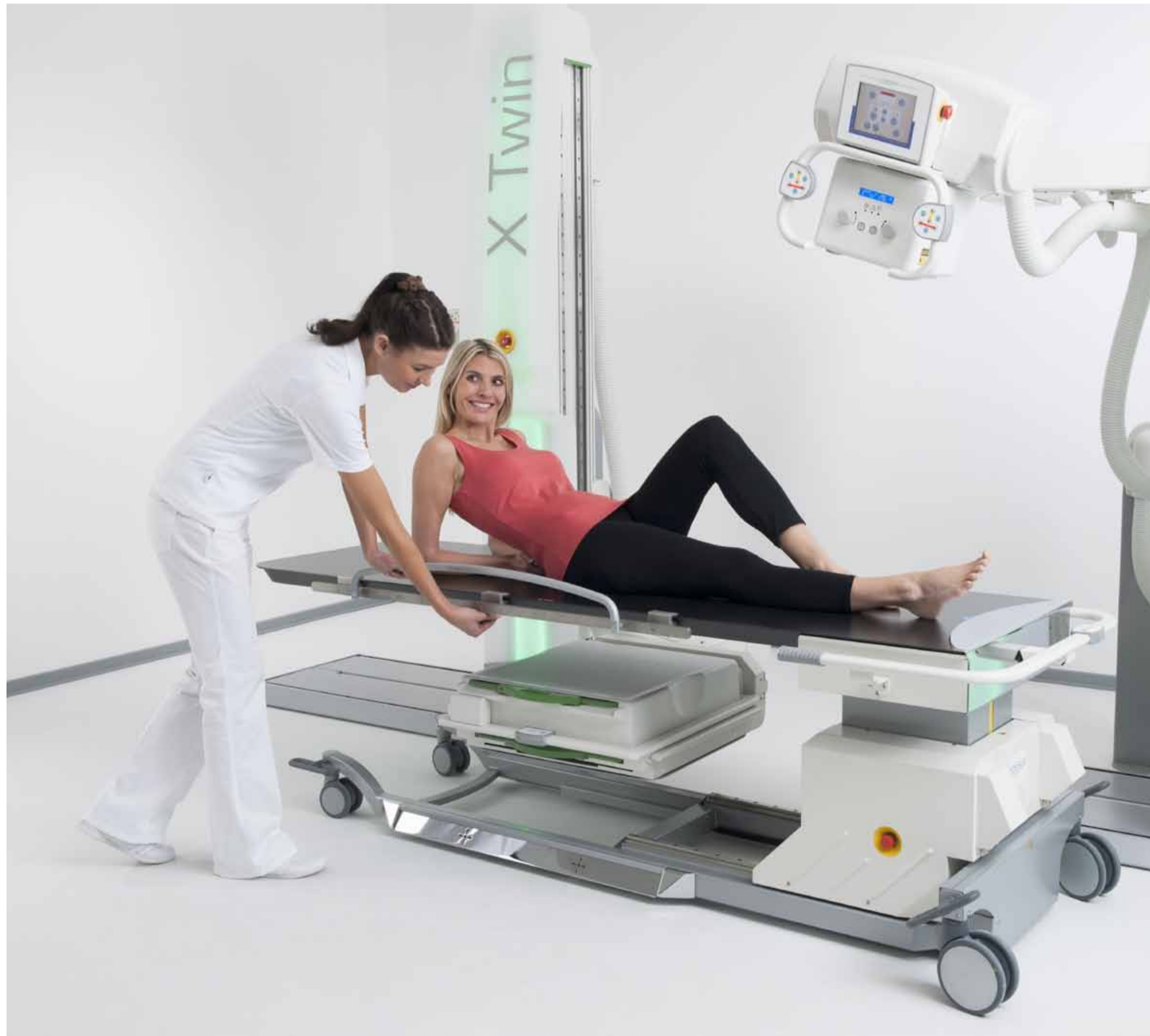

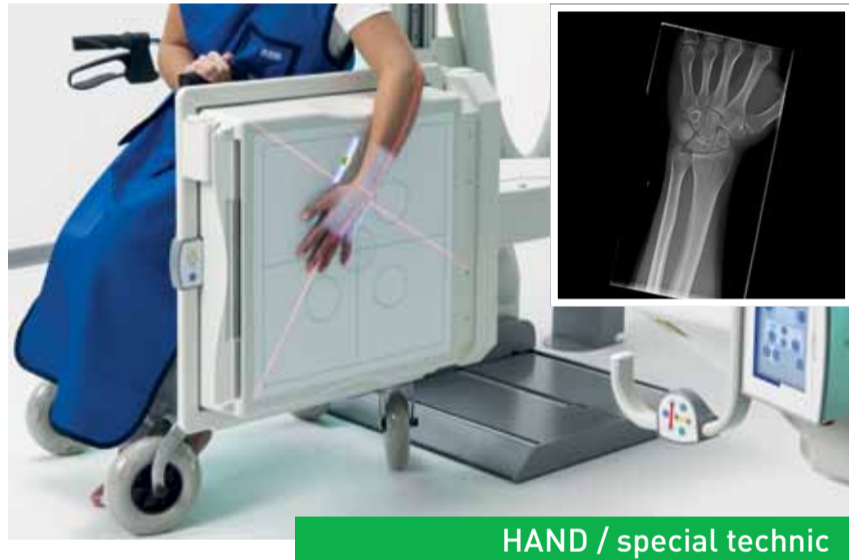

HAND / special technic



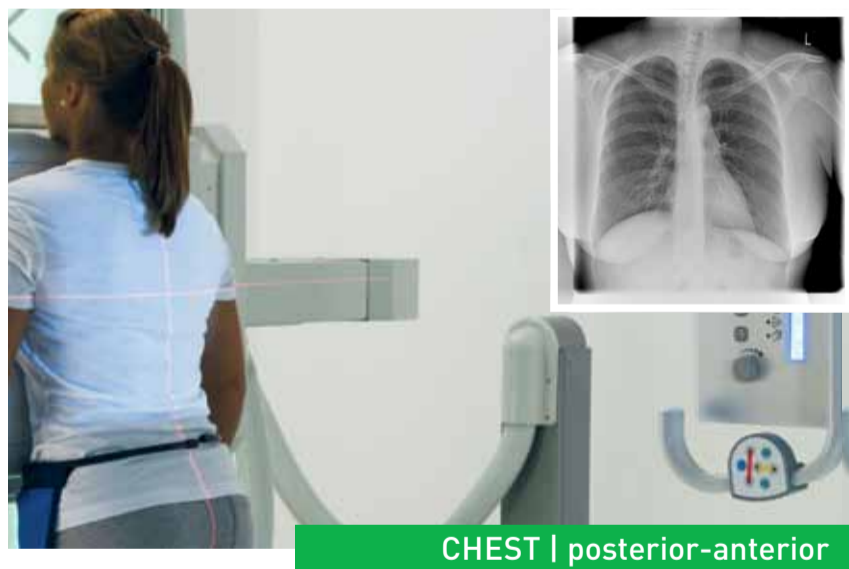

CHEST | posterior-anterior



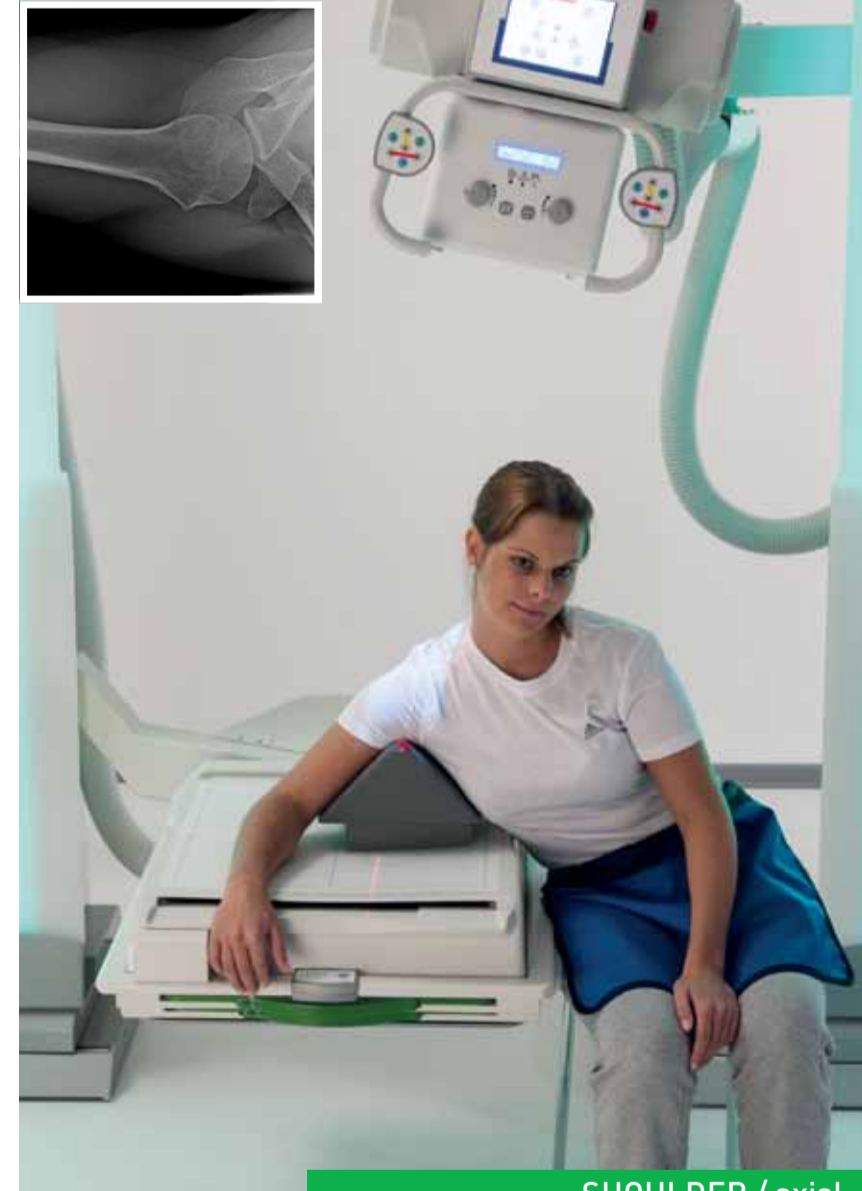

SHOULDER / axial



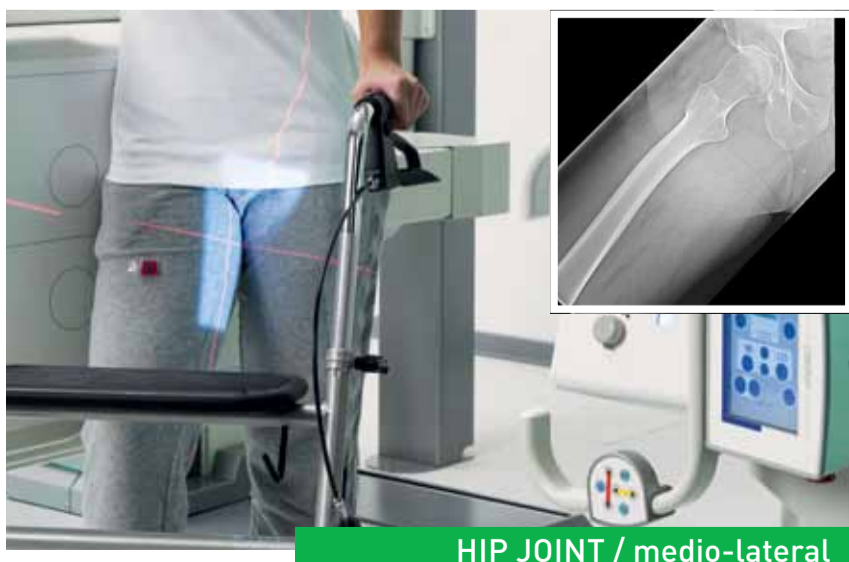

HIP JOINT / medio-lateral



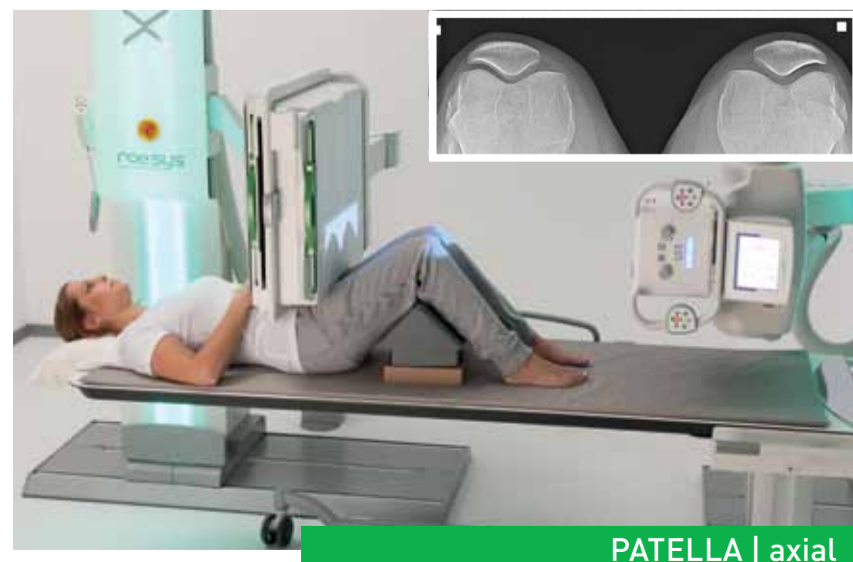

PATELLA | axial



WHOLE SPINE



STITCHING



WHOLE LEG